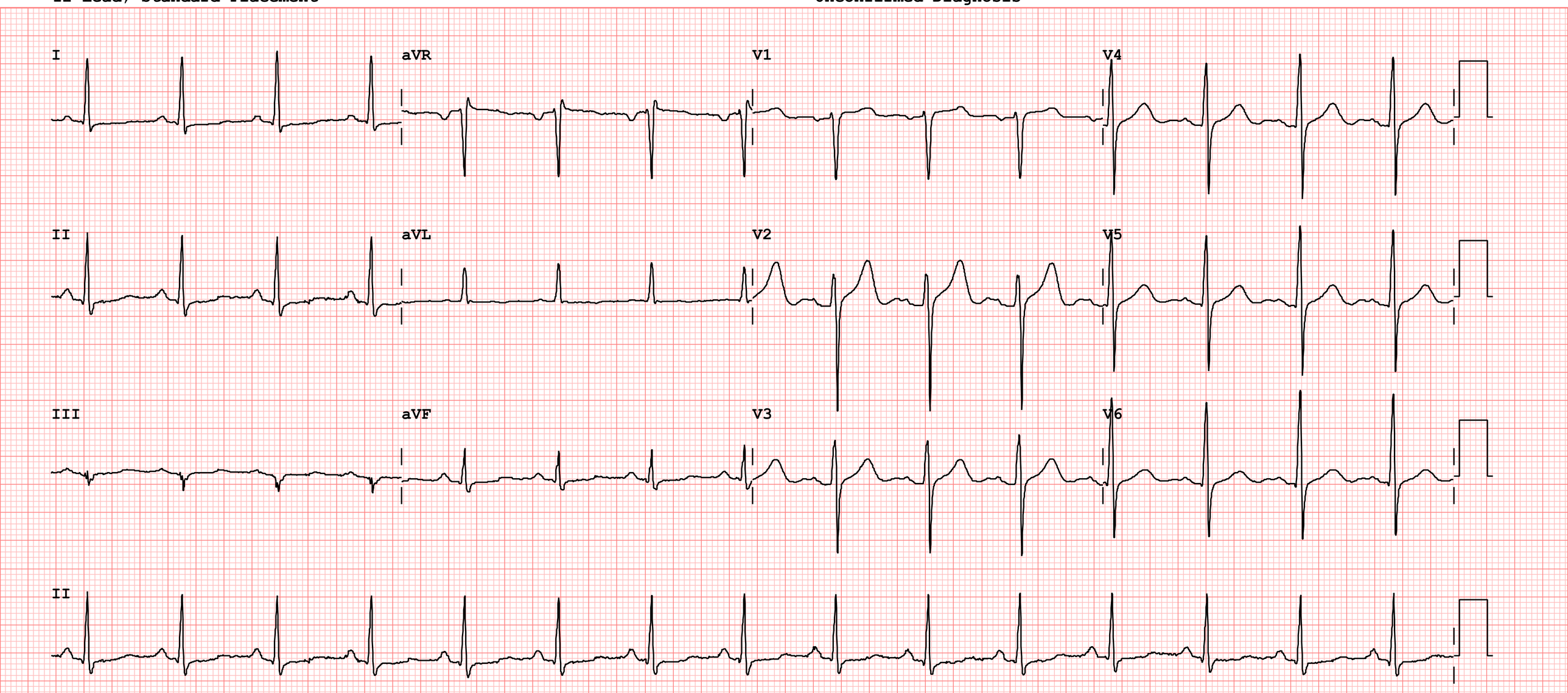
MODEM MORALIMOHAN 04/09/2021 11:55:58

43 Years Male SRINIVASA HEART CENTRE,HNK,WGL.

Rate	90	. SINUS RHYTHM.....	.....normal P axis, V-rate 50- 99
RR	667	. NONSPECIFIC T ABNORMALITIES, LATERAL LEADS.....	.....T <-0.10mV, I aVL V5 V6
PR	155	. ST ELEV, PROBABLE NORMAL EARLY REPOL PATTERN.....	.....ST elevation, age<55
QRSD	92		
QT	378		
QTcB	463		
QTcF	433		
--AXIS--			
P	55		
QRS	14		
T	77		

- ABNORMAL ECG -

12 Lead; Standard Placement Unconfirmed Diagnosis



Device: Speed: 25 mm/sec Limb: 10 mm/mV Chest: 10.0 mm/mV F 60~ 0.15-150 Hz 100B CL P?